Neuroimage



Optic tract and internal capsule lesion in a patient with Wernicke-Korsakoff syndrome

Micaela Anahí Hernández¹, Francisco J. Varela¹ & Catalina Bensi¹

A 72-year-old man, presented with a one-week history of confusion and an anterograde amnesic disorder accompanied by confabulation, with lack of insight to his symptoms.

Medical history included alcohol abuse and admitted twenty-years of alcohol ingestion (approximately 186 gr/day).

Neurologic examination was notable for slightly decreased consciousness, disorientation to time, severe anterograde amnesia and unsteadiness of stance and gait with four limb ataxia.

A metabolic blood panel including liver profile showed alanine aminotransferase mildly elevated (66 UI/L) with elevated gammaglutamyl-transpeptidase (gGT: 426 UI/L). Tests for HIV, syphilis and vitamin B12 levels were negative.

Review of initial brain MRI showed a symmetrical, increased fluid-attenuated inversion recovery (FLAIR) signal lesion extending through the hypothalamus, periaqueductal area, mamillary bodies, bilateral anterior thalami, chiasm, both optic tracts and posterior limbs of both internal capsules with restricted diffusion and patchy contrast enhancement (Figure 1, 1a–1b).

A possible Wernicke-Korsakoff syndrome diagnosis was achived. Following the initial examination, the patient was initiated on prophylactic parenteral thiamine reposition.

CSF analysis showed elevated proteins (174 mg/dl) and lactate concentration (2.9 mmol/L). Cytologic and immunocytochemical study showed no neoplastic processes. Screening of autoimmune antibodies in CSF and paraneoplastic antibodies in serum were negative. EEG and full-body CT scans were unremarkable.

Thiamine serum levels were normal (16,5 ug/L) (blood sample collected previous to reposition).

Finally, a neurocognitive test indicated malperformance in tasks related to immediate and delayed recall and disturbances in recent and remote memory with confabulation.

A new brain MRI after supplementation showed regression of the previous lesion (Figure 1, 2a-2b).

He was discharged one month later with residual anterograde amnesia and gait instability that are still present eleven months later, at the last follow up.

© The author; licensee Universidad de la Costa - CUC. J. Appl. Cogn. Neurosci. vol. 1 no. 1, pp. 101-103. Junio - Dicembre, 2020 Barranquilla. ISSN 2745-0031





¹ Neurology department, Fleni (Buenos Aires, Argentina)

Correspondence:

Micaela A. Hernández Neurology department, Fleni (Buenos Aires, Argentina) E mail: mhernandez@fleni.org.ar

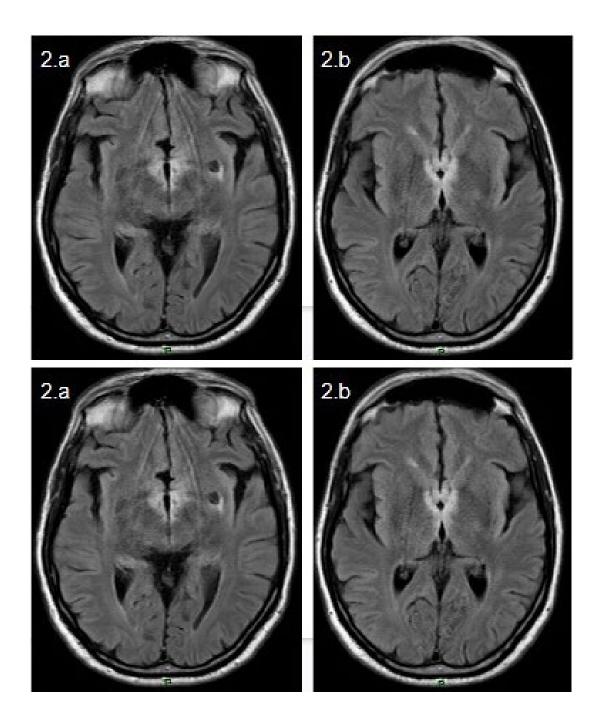

Figure 1. (1) Axial FLAIR MRI sequence showing extensive, symmetrical, hyperintense lesion in chiasm and both optic tracts (1.a) and periaqueductal area, hypothalamus and posterior limb of internal capsules (1.b). (2) Axial FLAIR MRI sequence showing regression of the hyperintense lesion one month after thiamine reposition in chiasm and both optic tracts (2.a) and periaqueductal area, hypothalamus and posterior limb of internal capsules (2.b) Source: Authors.

Wernicke's encephalopathy (WE) prototypical clinical triad consists of motor problems such as ataxia or gait incoordination, ocular signs (commonly ophthalmoparesis and nystagmus) and mental status changes (Wicklund & Knopman, 2013; Isenberg-Grzeda, Rahane, DeRosa, Ellis & Nicolson, 2016). Thiamine (vitamin B1) deficiency secondary to alcoholism is the most common etiologic factor (Isenberg et al., 2016). If left untreated or undertreated, there is an increased risk of developing a chronic sequelae: the Korsakoff's Syndrome (KS), characterized with loss of working memory and confabulation with sparing of remote memories (Sullivan & Pfefferbaum, 2009; Sinha, Kataria, Kolla, Thusius & Loukianova, 2019). Both syndromes together are termed Wernicke-Korsakoff syndrome (WKS).

Even though diagnosis of WKS remains primarily clinical3, brain MRI findings in previously reported typical locations (Wicklund & Knopman, 2013; Isenberg, et al., 2016) are highly specific of this syndrome, suggesting MRI is a valuable confirmation tool.

Normal thiamine serum levels shouldn't dismiss the initial suspicion, as its blood concentration does not necessarily reflect brain tissue's concentration (Sinha et al., 2019).

Our case suggests that, even when MRI lesions are not characteristic, intravenous thiamine reposition should be immediately initiated if WKS is suspected, considering the patient's outcome depends on prompt diagnosis and adequate treatment.

References

- Isenberg-Grzeda, E., Rahane, S., DeRosa, A., Ellis, J. & Nicolson, S. (2016).
 Wernicke-Korsakoff syndrome in patients with cancer: a systematic review. *The Lancet Oncology*, 17(4), e142–e148. https://doi.org/10.1016/S1470-2045(16)00037-1
- Sinha, S., Kataria, A., Kolla, B., Thusius,
 N. & Loukianova, L. (2019). Wernicke Encephalopathy-Clinical Pearls.
 Mayo Clinic Proceedings, 94(6), 1065–1072. https://doi.org/10.1016/j.mayocp.2019.02.018
- Sullivan, E. & Pfefferbaum, A. (2009). Neuroimaging of the Wernicke-Korsakoff syndrome. *Alcohol and Alcoholism*, 44(2), 155–165. https://doi.org/10.1093/ alcalc/agn103
- Wicklund, M. & Knopman, D. (2013). Brain MRI findings in Wernicke encephalopathy. *Neurology Clinical Practice*, 3(4), 363–364. https://doi.org/10.1212/ CPJ.0b013e3182a1ba00

Micaela Anahí Hernández: MD: Medical, Neurology department, FLENI (Buenos Aires, Argentina).

Francisco J. Varela: MD: Medical (National University of the Rosario).

Catalina Bensi: MD: Medical (University of Buenos Aires).